

Fig. 1. Measures taken for this study. The *red line* represents the initial philtral insertion. The *blue line* represents the theoretical upper lip level after a theoretical upper lip lift and thus the new philtral crest insertion. In this patient, the upper lip lift at this level would have displaced more than 1.72 times the initial value, which means more than three-fourths of the philtrum width (*yellow line*).

Correspondence to Dr. Georgiou St. Roch University Hospital of Nice 5 Pierre Devoluy 06000 Nice, France char.georgiou@gmail.com

DISCLOSURE

The authors have no financial interest to declare in relation to the content of this communication.

REFERENCES

- Raphael P, Harris R, Harris SW. Analysis and classification of the upper lip aesthetic unit. *Plast Reconstr Surg.* 2013;132:543–551.
- Moragas JS, Vercruysse HJ, Mommaerts MY. "Non-filling" procedures for lip augmentation: A systematic review of contemporary techniques and their outcomes. J Craniomaxillofac Surg. 2014;42:943–952.
- 3. Rogers CR, Meara JG, Mulliken JB. The philtrum in cleft lip: Review of anatomy and techniques for construction. *J Craniofac Surg.* 2014;25:9–13.
- Mori A, Nakajima T, Kaneko T, Sakuma H, Aoki Y. Analysis of 109 Japanese children's lip and nose shapes using 3-dimensional digitizer. Br J Plast Surg. 2005;58:318–329.
- Waldman SR. The subnasal lift. Facial Plast Surg Clin North Am. 2007;15:513–516, viii.

Combined Base Imbrication and Top Hat Nipple Reduction

Sir:

The nipple-areola complex holds an important psychological place, as it is the center focus of the breast mound. Just as the absence of the nipple is debilitating, so too is the presence of hypertrophic and/or inverted nipples. The nipple is composed internally of a series of lactiferous ducts that are responsible for connecting the mammary gland and supplying milk during lactation. Nipple sensation is derived from the anterior and the third, fourth, and fifth lateral cutaneous intercostal nerves. Blood supply to the nipple is predominantly from a plexus of vessels branching from the internal thoracic artery.

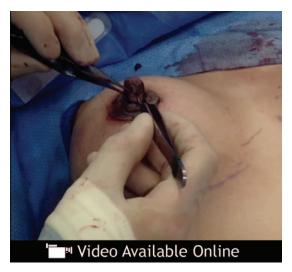

Video. Supplemental Digital Content 1 demonstrates a technique for nipple reduction, *http://links.lww.com/PRS/B165*.

Vecchione used a split-thickness skin graft after direct tip amputation.⁴ This method, however, cuts through the nipple core housing the lactiferous ducts, most likely creating a functional disruption of breast feeding. Circumcision techniques around the nipple base have been used to decrease height and diameter without compromising lactation.^{5,6} As such, wedge resections of the nipple should be placed vertically to maximize nipple sensation.⁷

The "average" nipple is generally agreed to be 1 cm in diameter and 1 cm in anterior projection, with a ratio of 1:3.6 (or 28 percent) nipple-to-areola diameter. Elongated nipples are more common in postpartum women and also occur more frequently among Asian women than among Caucasian women. 10

We present a video for documentation of a technique for nipple reduction. (See Video, Supplemental Digital Content 1, which demonstrates a technique for nipple reduction, http://links.lww.com/PRS/B165.) It is a modification of the Cheng top hat technique. The wedge excision is greater in width and then imbricated as a burrow triangle to further decrease nipple height and maximize blood supply and sensation. The inferior excision can be further extended as a circumferential strip removal as advocated by Jin to maximize dimensional decrease (Fig. 1).

We present this technique to maximize reduction of length predominantly. The Jin technique increases the volume of nipple within the skin with two wedges to compensate. This technique places the wedge at the 6-o'clock position only, avoiding a scar the patient can see from above, or at the 12-o'clock

Supplemental digital content is available for this article. Direct URL citations appear in the text on PRSJournal.com; simply click on the URL to access this material.

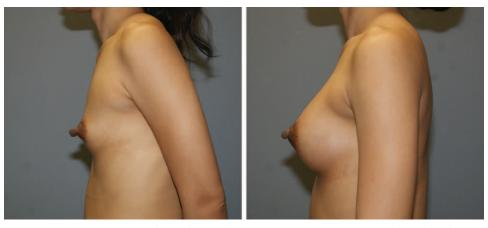

Fig. 1. A 28-year-old woman who underwent breast augmentation surgery with nipple reduction shown (*left*) preoperatively and (*right*) 2 months postoperatively.

position. The imbrication of the base widens the relative base, which can help change the mushroom-ona-stalk appearance that commonly occurs during the postnatal period. The modified top hat component of Cheng allows more control of the height. The wedge and top hat nipple reduction technique with imbrication of the base allows control of height, width, and shape of the new nipple.

DOI: 10.1097/PRS.00000000000000724

Gabrielle LaBove, B.S. DAVinci Plastic Surgery

Steven P. Davison, M.D., D.D.S. Georgetown University School of Medicine

Georgetown University School of Medicine Washington, D.C.

Correspondence to Dr. Davison DAVinci Plastic Surgery 3301 New Mexico Avenue NW, Suite 236 Washington, D.C. 20016 linsey@davinciplastic.com

DISCLOSURE

The authors have no financial interest to declare in relation to the content of this article.

REFERENCES

- 1. Ramsay DT, Kent JC, Hartmann RA, Hartmann PE. Anatomy of the lactating human breast redefined with ultrasound imaging. *J Anat.* 2005;206:525–534.
- Jaspars JJ, Posma AN, van Immerseel AA, Gittenberger-de Groot AC. The cutaneous innervation of the female breast and nipple-areola complex: Implications for surgery. Br J Plast Surg. 1997;50:249–259.
- van Deventer PV. The blood supply to the nipple-areola complex of the human mammary gland. *Aesthetic Plast Surg*. 2004;28:393–398.
- 4. Vecchione TR. The reduction of the hypertrophic nipple. *Aesthetic Plast Surg.* 1979;3:343–345.
- 5. Regnault P. Nipple hypertrophy: A physiologic reduction by circumcision. *Clin Plast Surg.* 1975;2:391–396.

- 6. Lai YL, Wu WC. Nipple reduction with a modified circumcision technique. *Br J Plast Surg.* 1996;49:307–309.
- Jin US, Lee HK. Nipple reduction using circumcision and wedge excision technique. Ann Plast Surg. 2013;70:154–157.
- 8. van Wingerden JJ. Nummular nipple hypertrophy and repair as part of an aesthetic nipple-areola unit. *Aesthetic Plast Surg.* 1997;21:408–411.
- Baxter RA. Nipple or areolar reduction with simultaneous breast augmentation. *Plast Reconstr Surg.* 2003;112:1918–1921; discussion 1922.
- Cheng MH, Smartt JM, Rodriguez ED, Ulusal BG. Nipple reduction using the modified top hat flap. *Plast Reconstr Surg.* 2006;118:1517–1525.

Orchialgia after Orchiectomy

Sir:

rchiectomy is an accepted treatment for testicular pain. 1-5 In one study, 73 percent of patients who underwent inguinal orchiectomy had complete pain relief; the remainder reported at least partial relief. Using a scrotal orchiectomy approach, these authors reported 55 percent relief of testicular pain. A laparoscopic approach for testicular pain has been described in which the genitofemoral nerve is resected.^{6,7} A different approach to testicular pain is to denervate the testicle instead of performing orchiectomy: this open approach, termed "microsurgical denervation," has been reported for treatment of orchialgia, with success rates approaching 85 to 100 percent.8-11 This requires microdissection of cord structures, preserving the testicular artery and vas deferens in patients who have not had an orchiectomy, but the genital branch of the genitofemoral nerve is not specifically identified. The purpose of the present report is to describe an extension of our treatment of groin pain of neural origin after hernia surgery¹²⁻¹⁴ to patients with persistent orchialgia after orchiectomy, focusing on identifying the genital branch of the genitofemoral nerve at the external